Tooth

William's Words in Science
Page 349 and 420



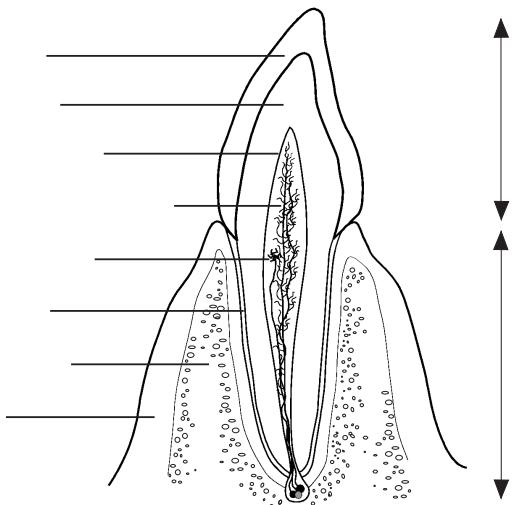

blood capillaries crown cement
dentine enamel gum jaw bone
nerve fibre pulp cavity root

Tooth

William's Words in Science
Page 349 and 420



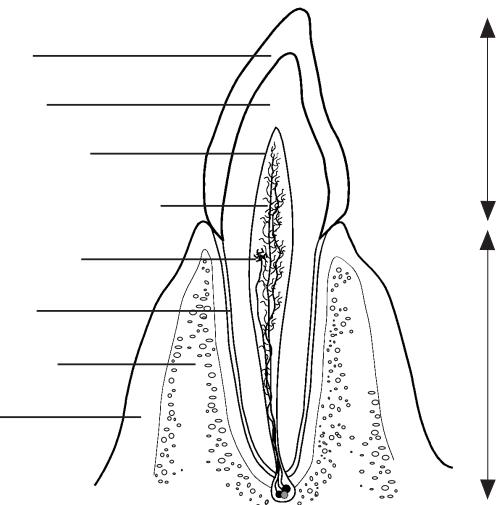

blood capillaries crown cement
dentine enamel gum jaw bone
nerve fibre pulp cavity root

Tooth

William's Words in Science
Page 349 and 420



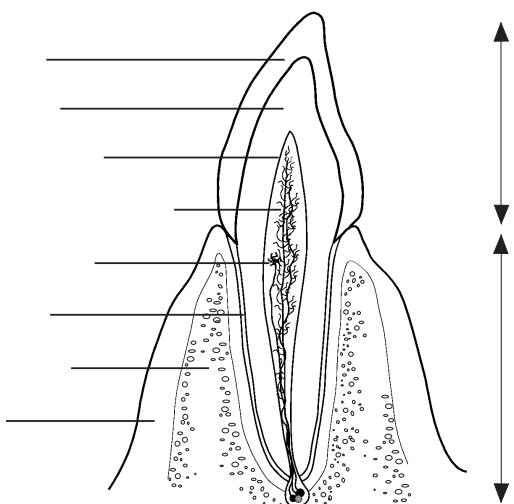

blood capillaries crown cement
dentine enamel gum jaw bone
nerve fibre pulp cavity root

Tooth

William's Words in Science
Page 349 and 420



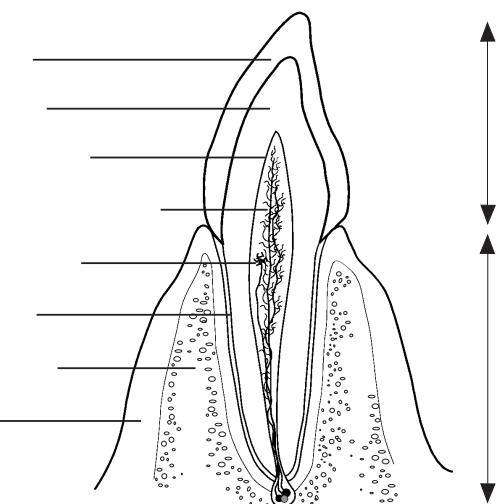

blood capillaries crown cement
dentine enamel gum jaw bone
nerve fibre pulp cavity root